



J . GIRON – P . FAJADET

F , 65 ans

Toux persistante, oppression thoracique

Pas de tabagisme

Pas de prise médicamenteuse

Pas d'exposition, professionnelle, aviaire....

- Examen clinique normal
- Biologie:
 - NFS Nle: Eosino $< 2\%$
 - Bilan immuno Nl
 - EFR sub normale

2 TDM

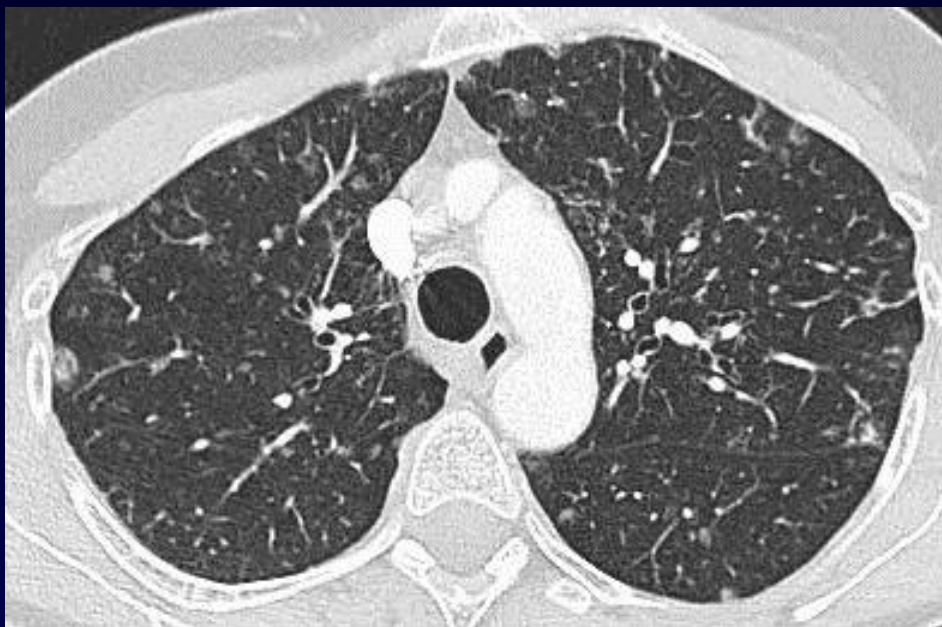

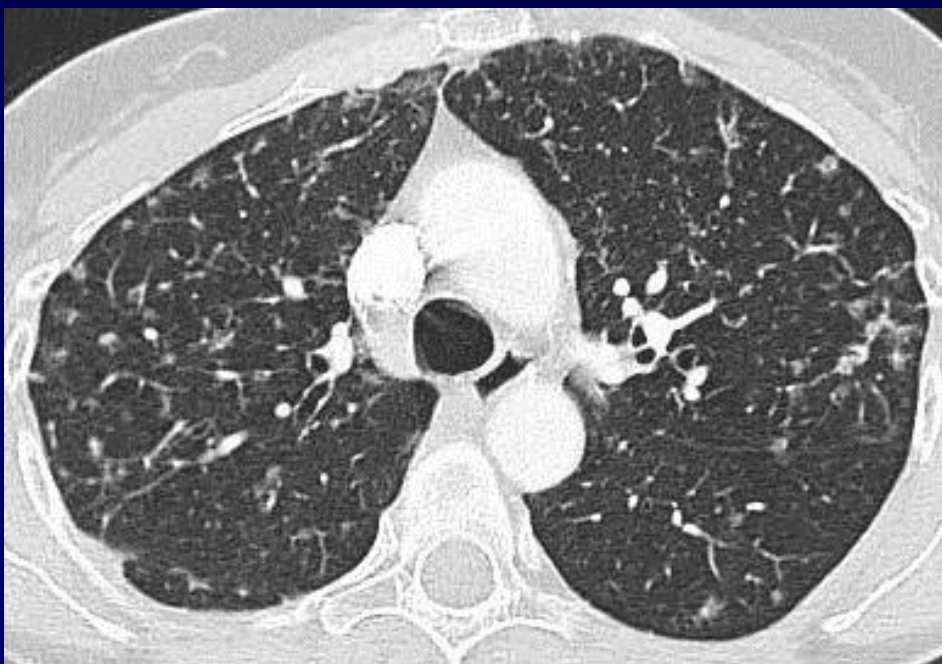

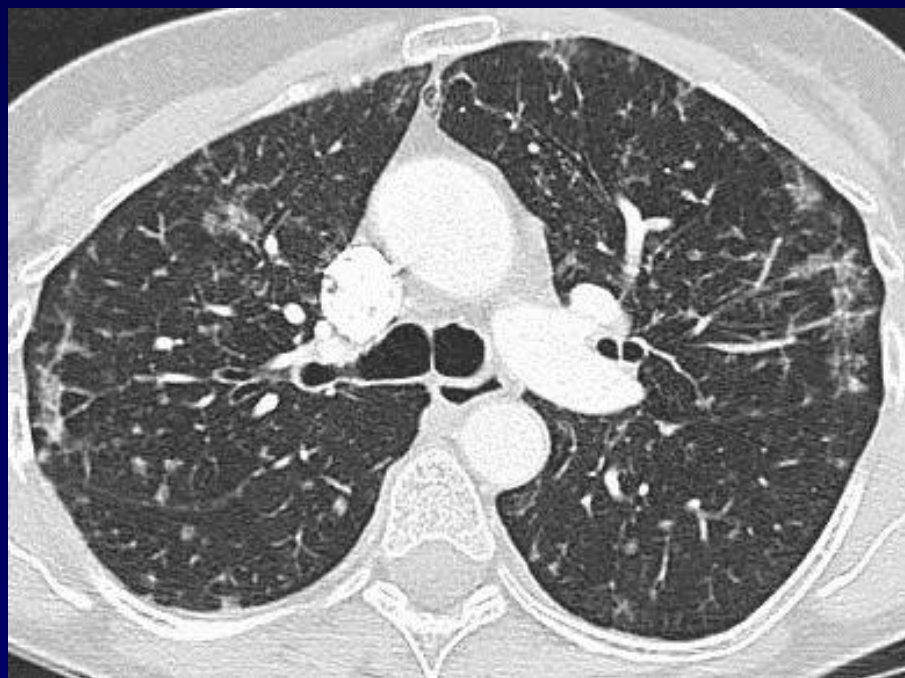

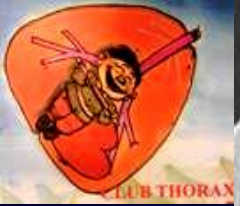

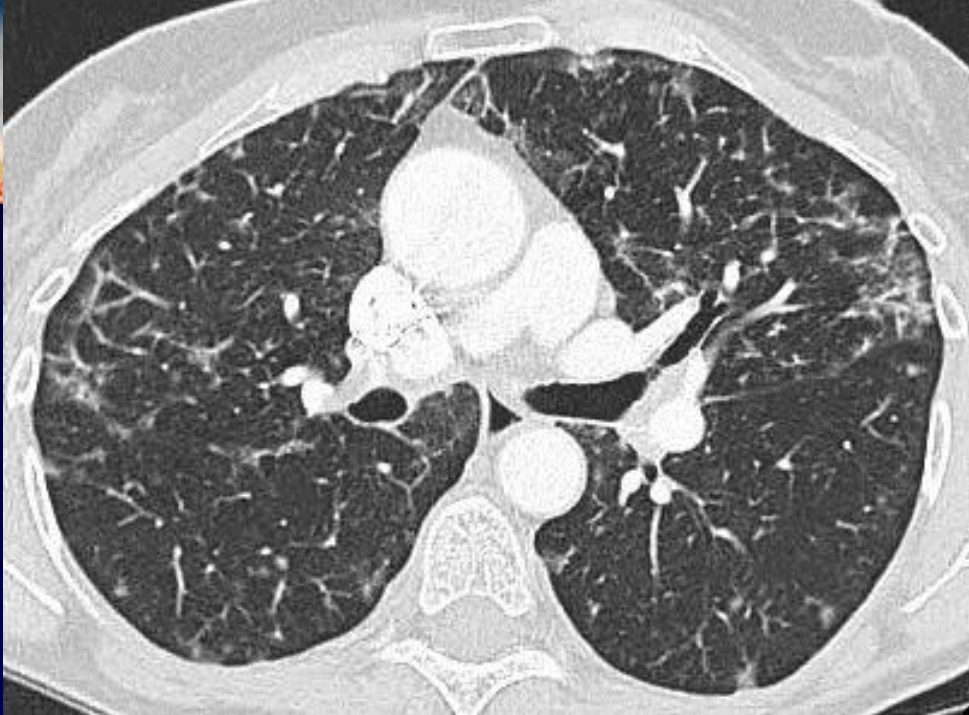

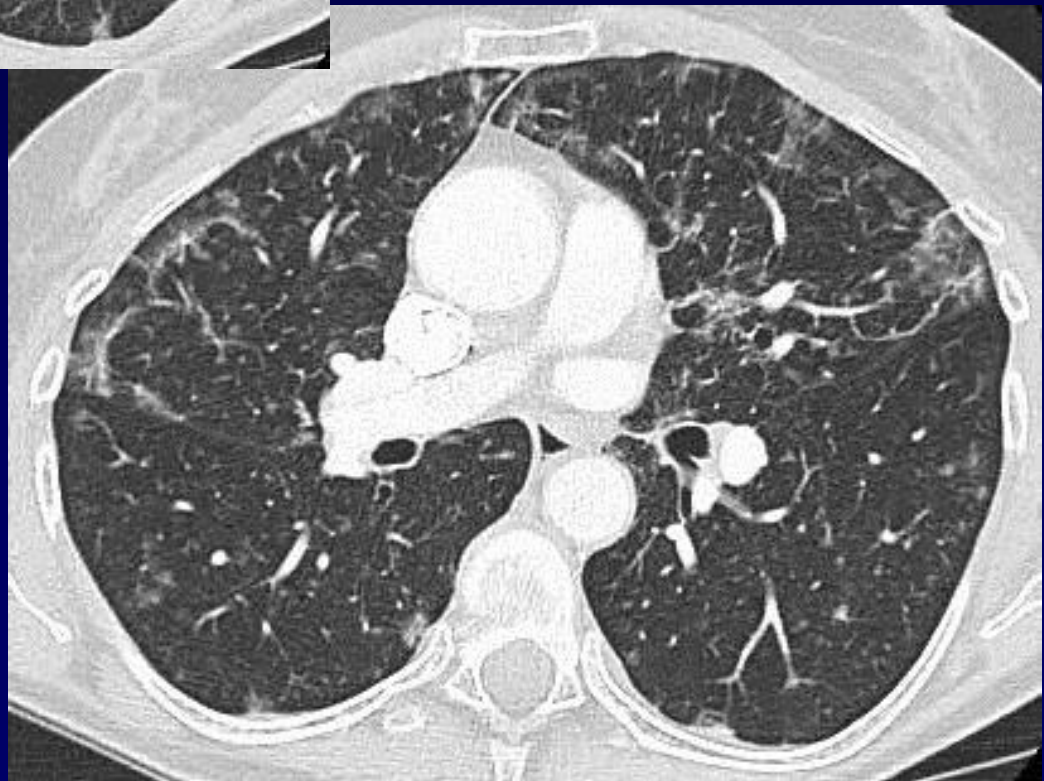

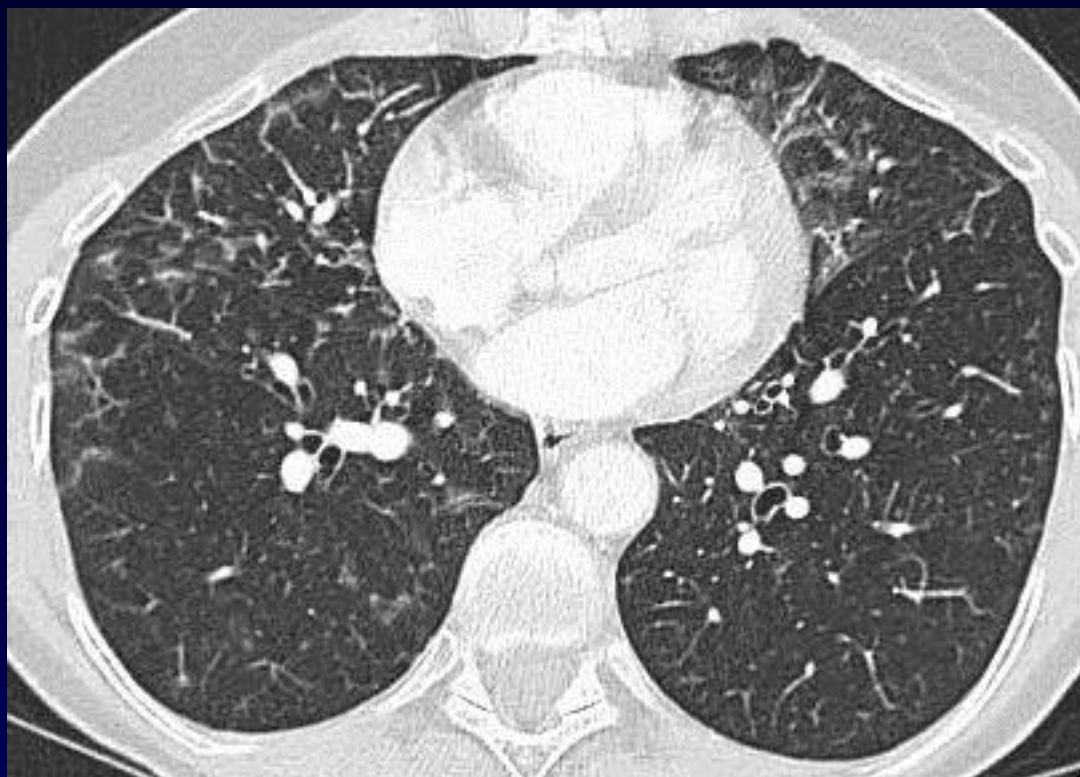

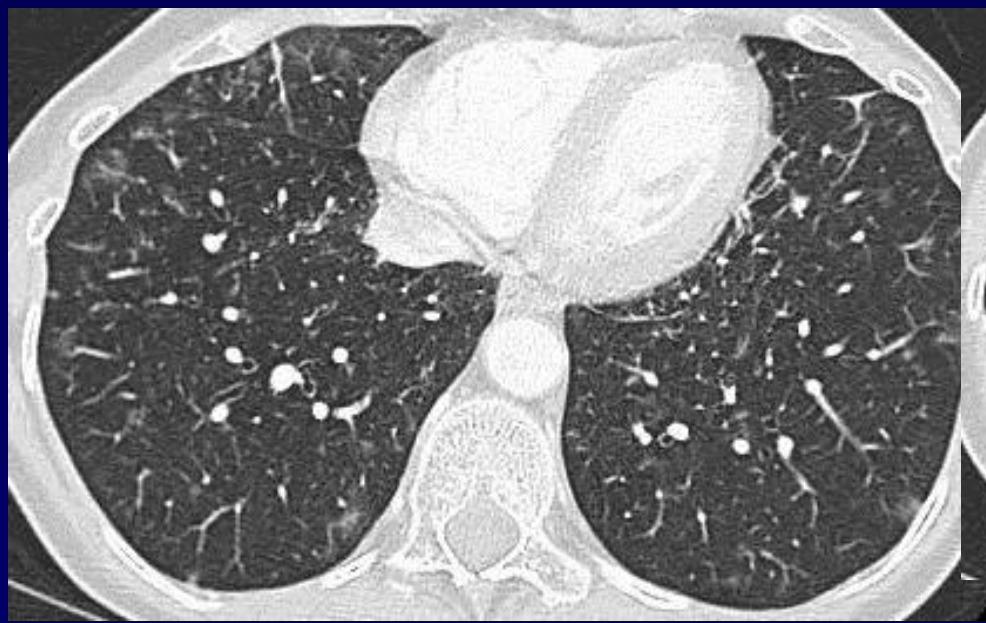

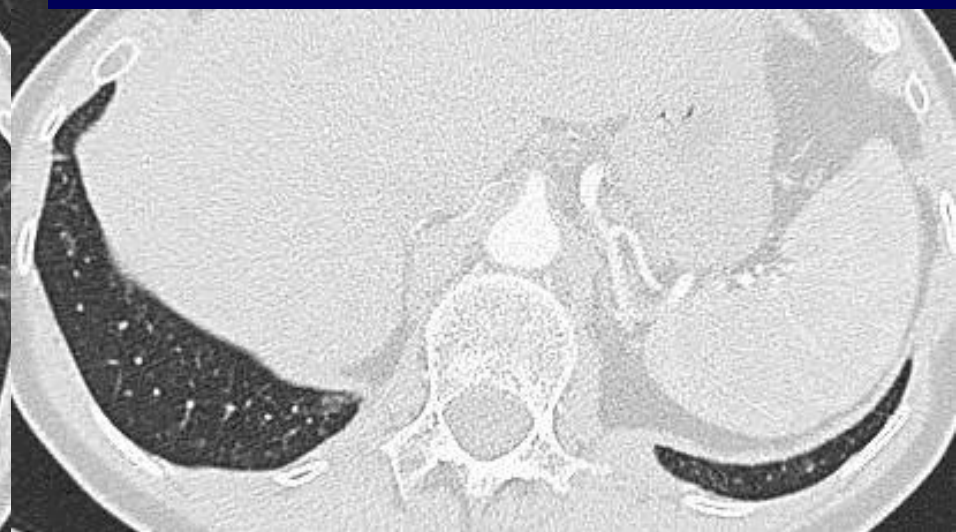

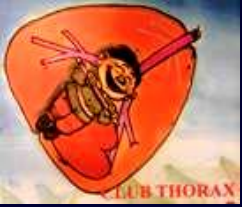

TDM 5 semaines après, Tt par Macrolides







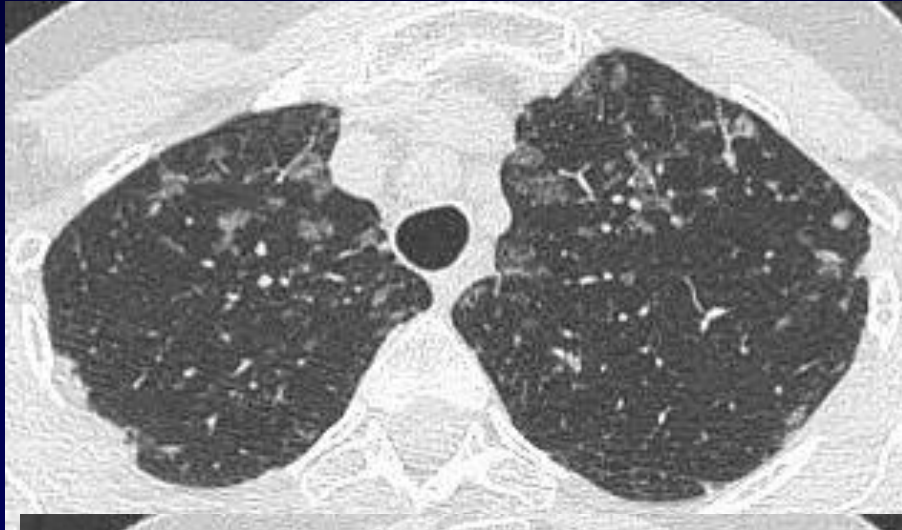

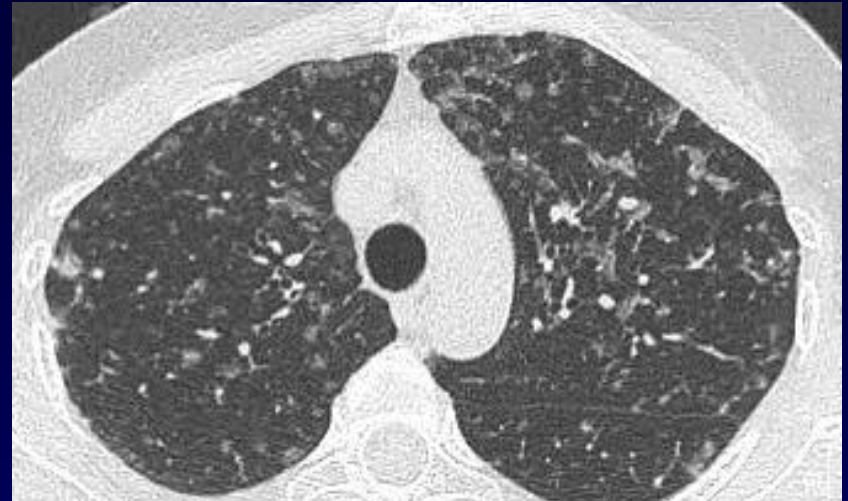

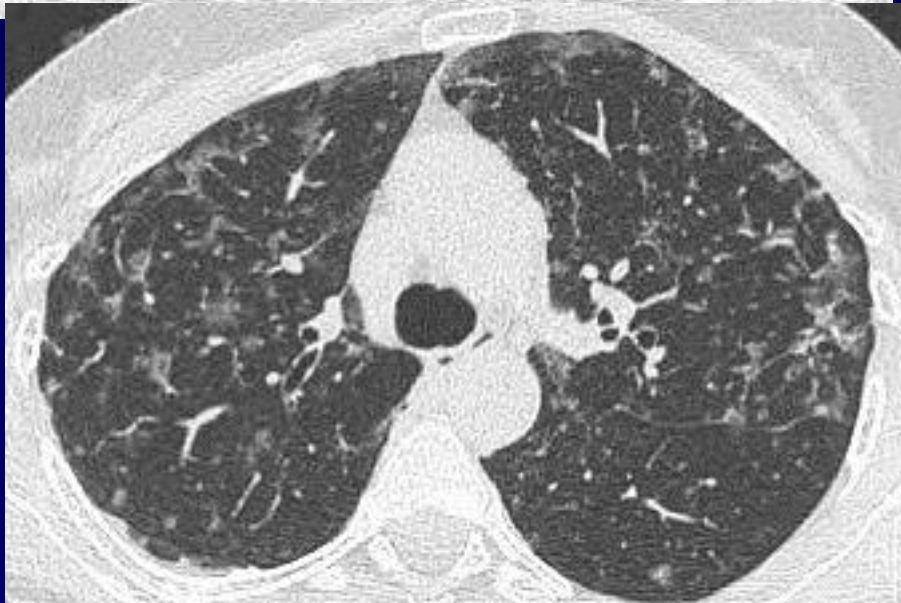

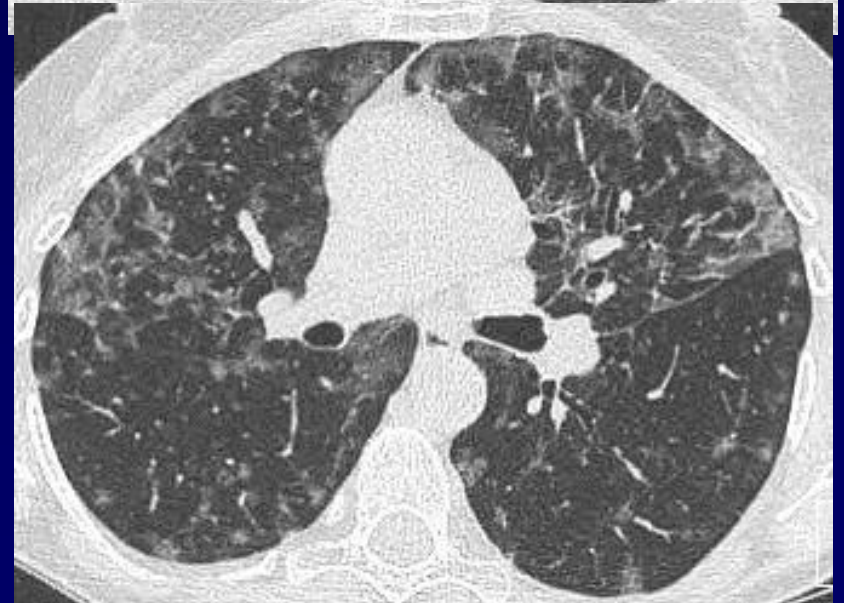

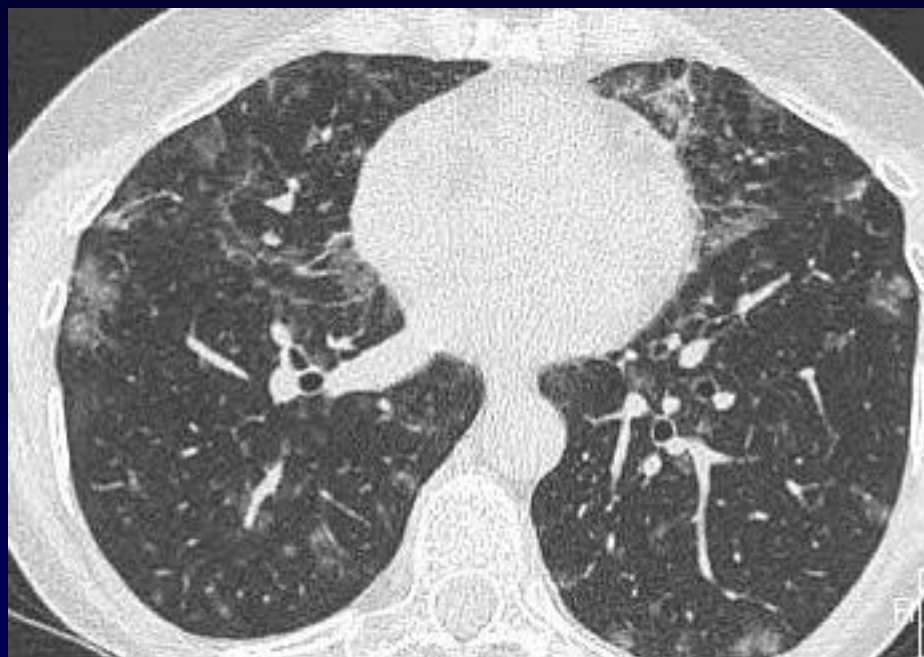

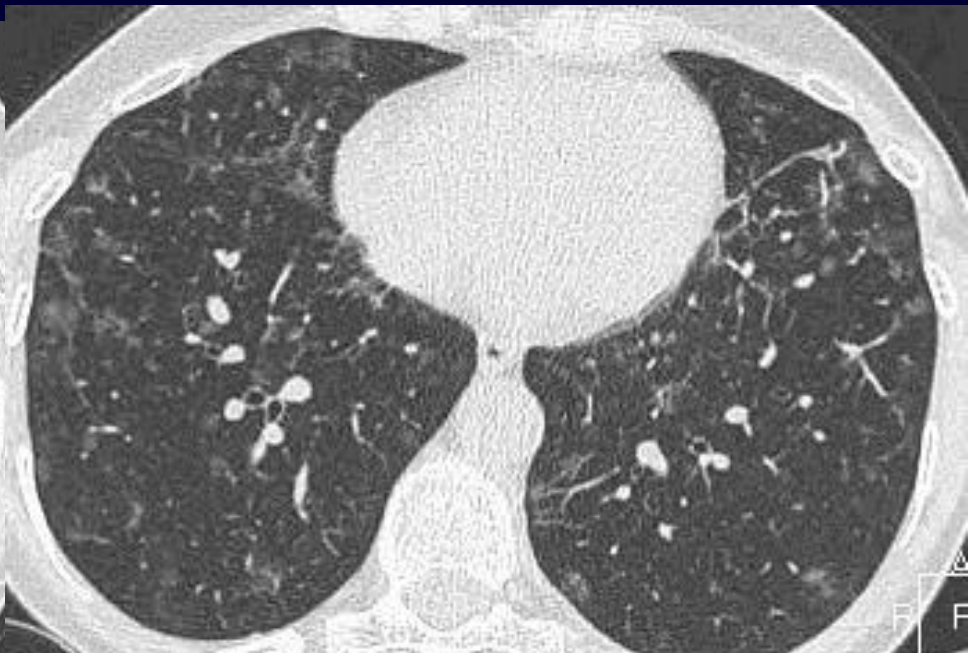

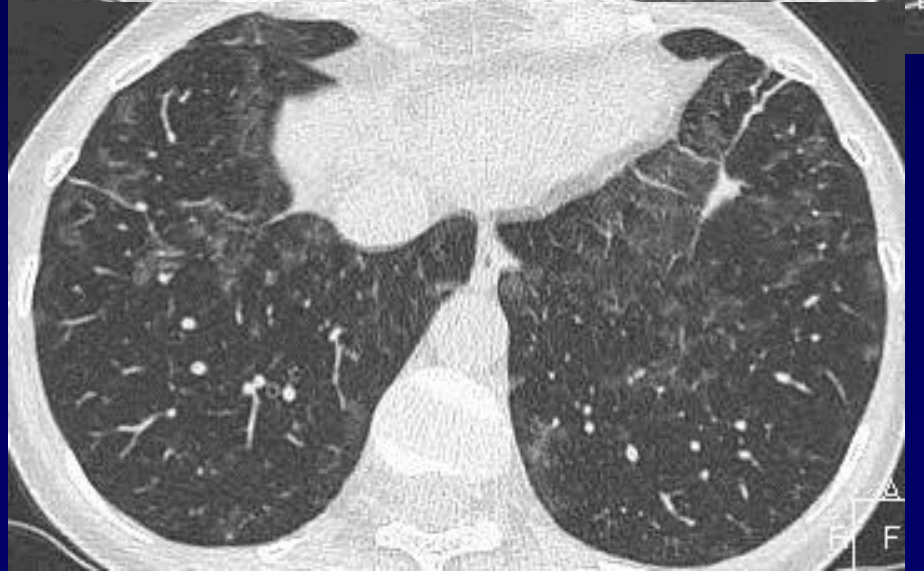

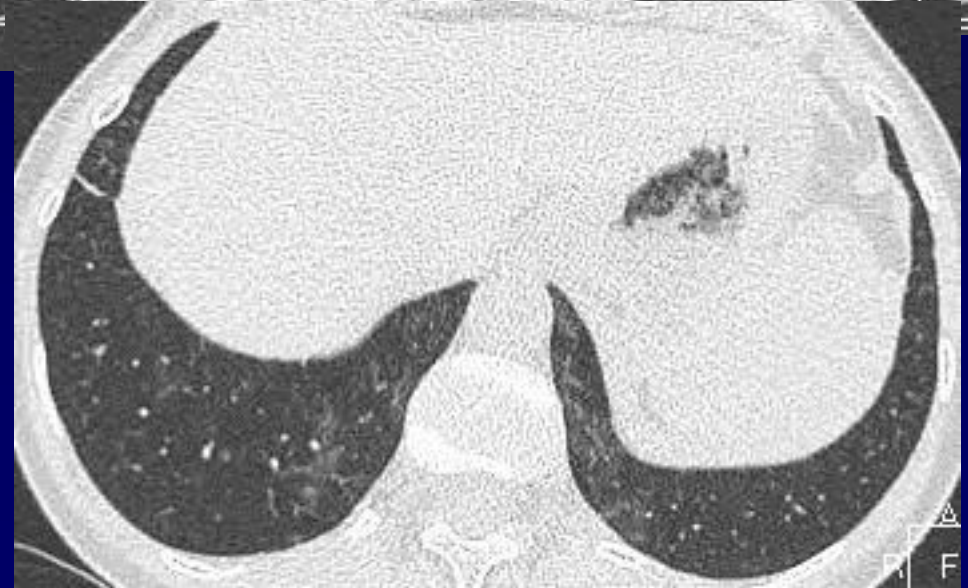

Sérologie négative
poumon de fermier
Eleveurs d'oiseaux

LBA: 360.000 Cell/ml

Macrophages: 38%, PNN: 4%, Lympho: 15%

Eosino: 43%



Diagnostic ?



Pneumopathie à Eosinophiles